Caso 1

M, 80anni giunto in P.S. con sospetto di patologia vascolare acuta e GCS 3.
Deficit di lato sn. Eseguite TC encefalo e TC toraco-addominale



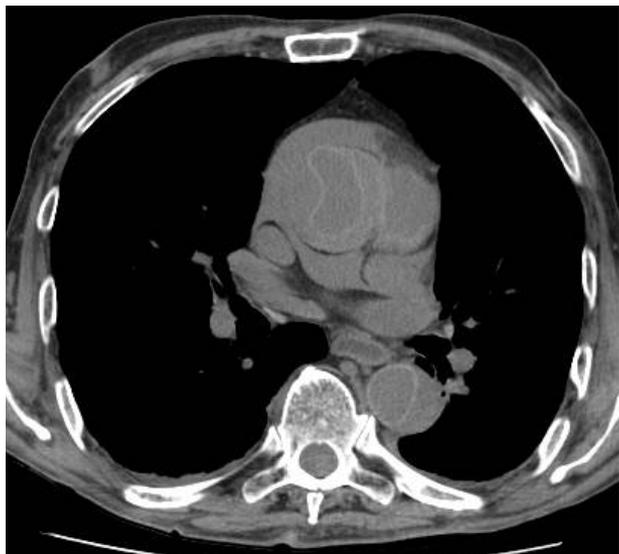

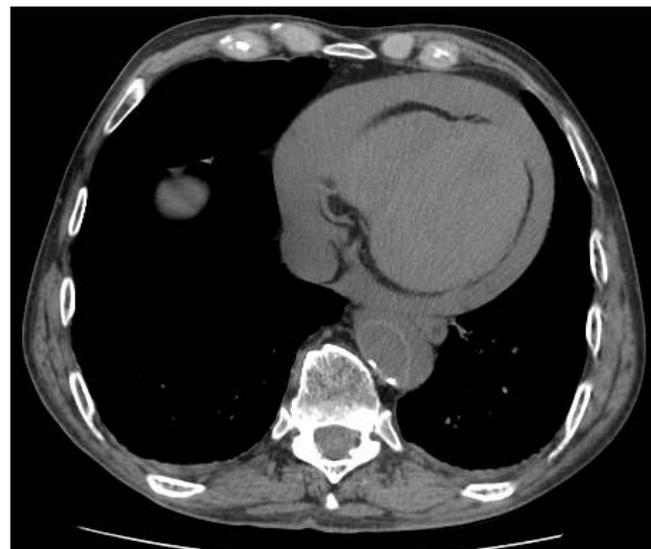

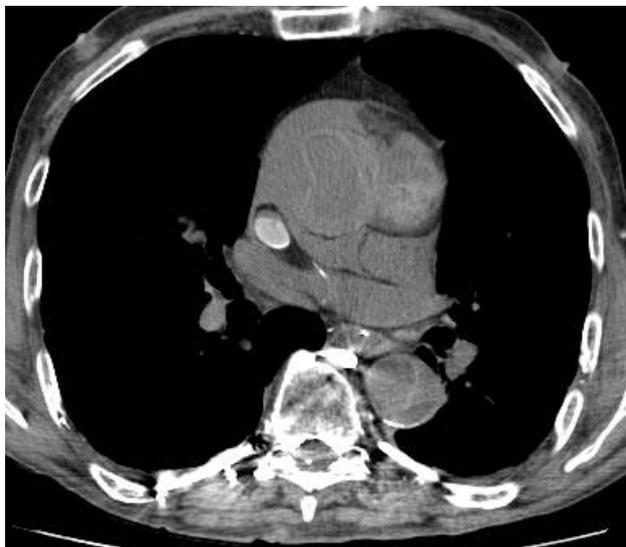

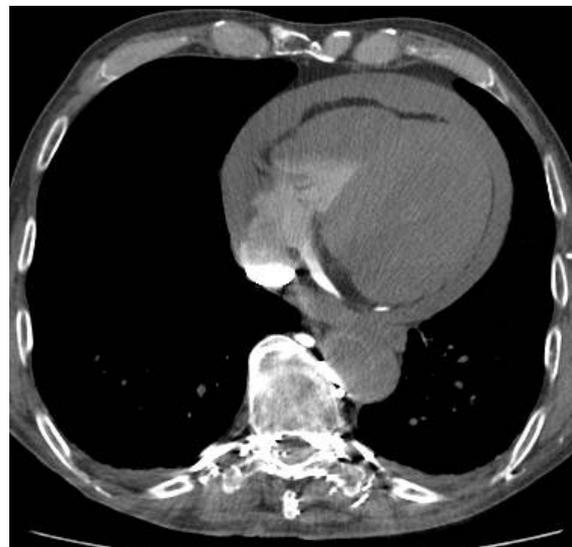

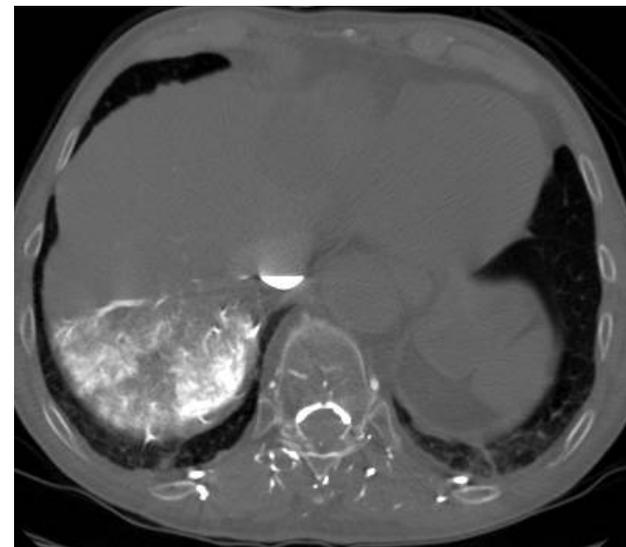

Caso 1

In base alle immagini fornite stilate un breve referto con le conclusioni diagnostiche finali.

